

FIG. 1

10

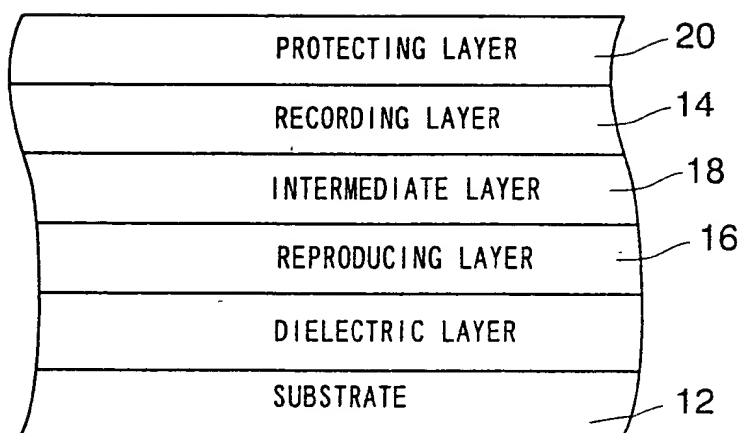

FIG. 2



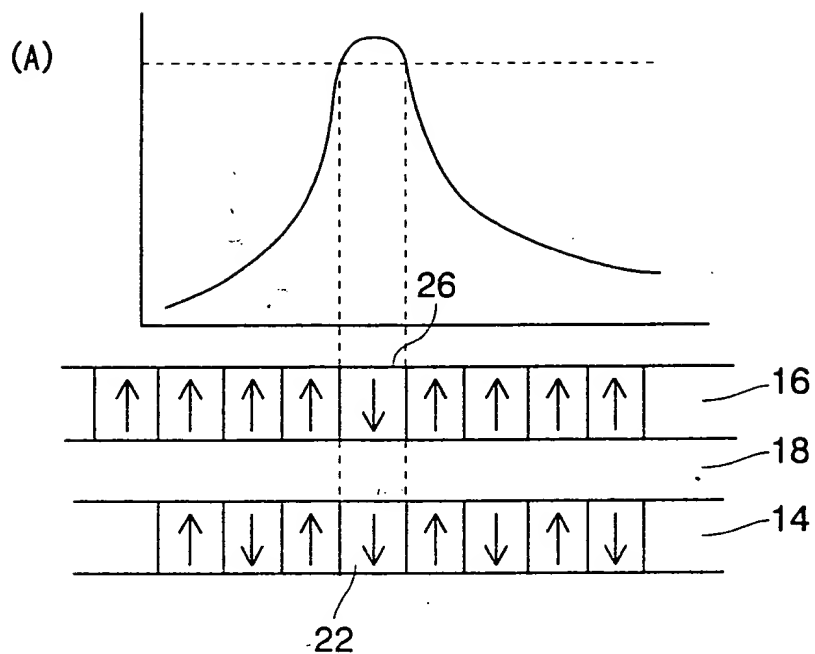

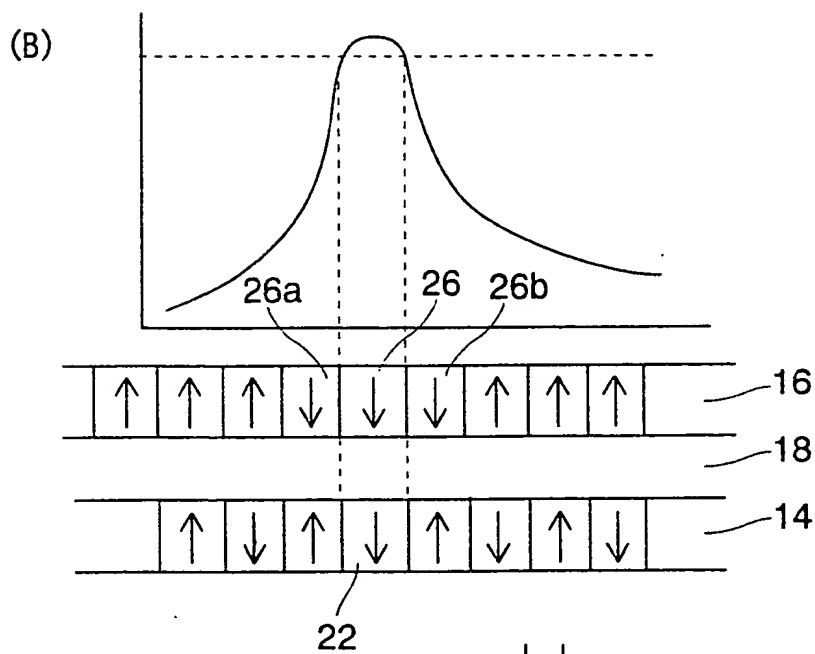

Hep

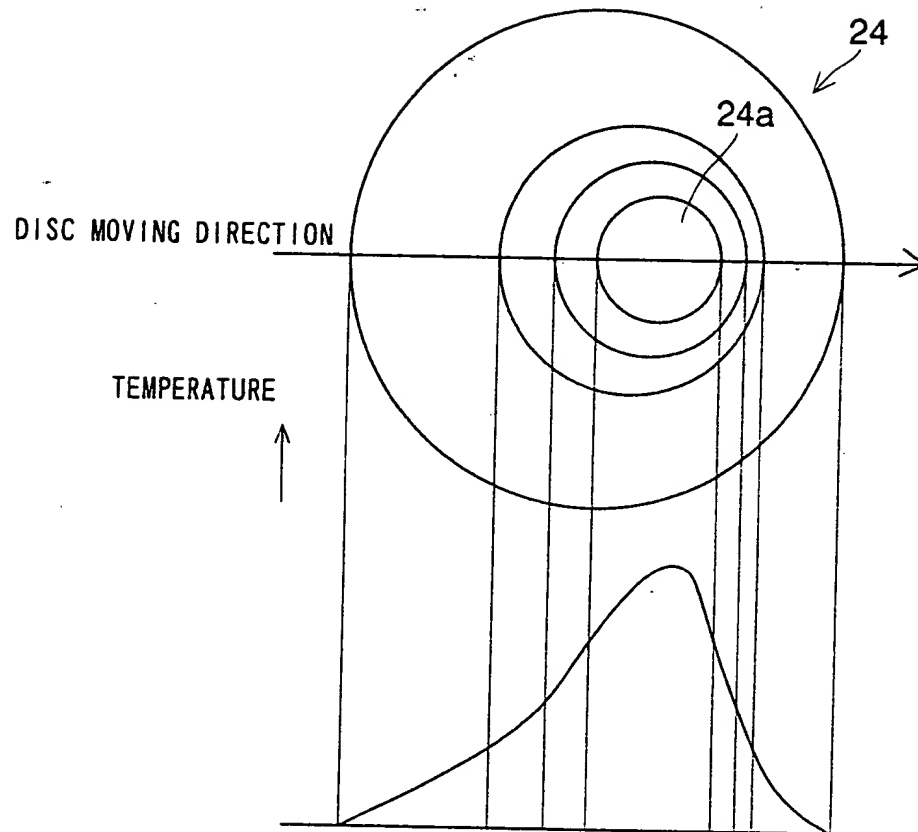

FIG. 4

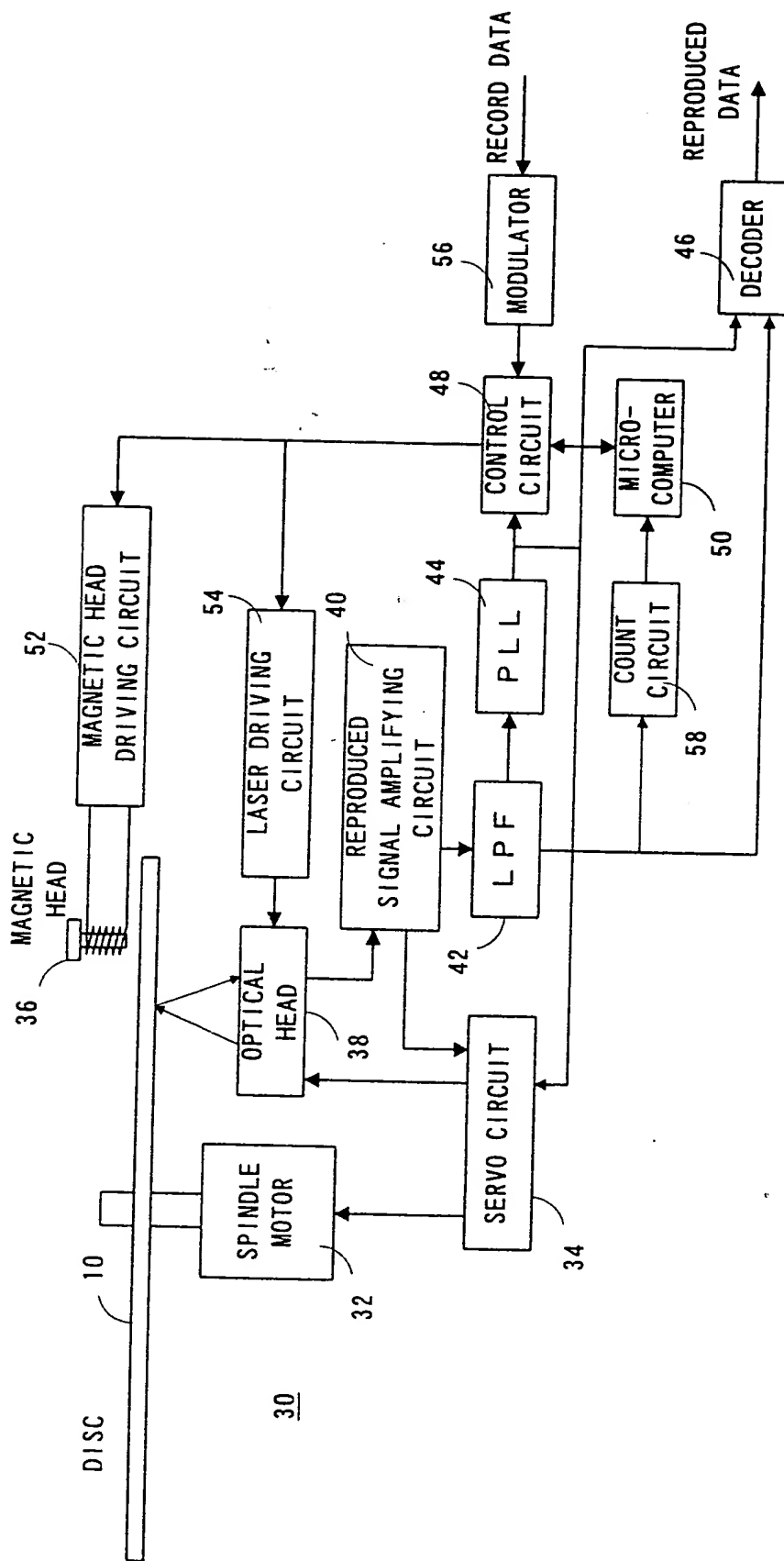

FIG. 5

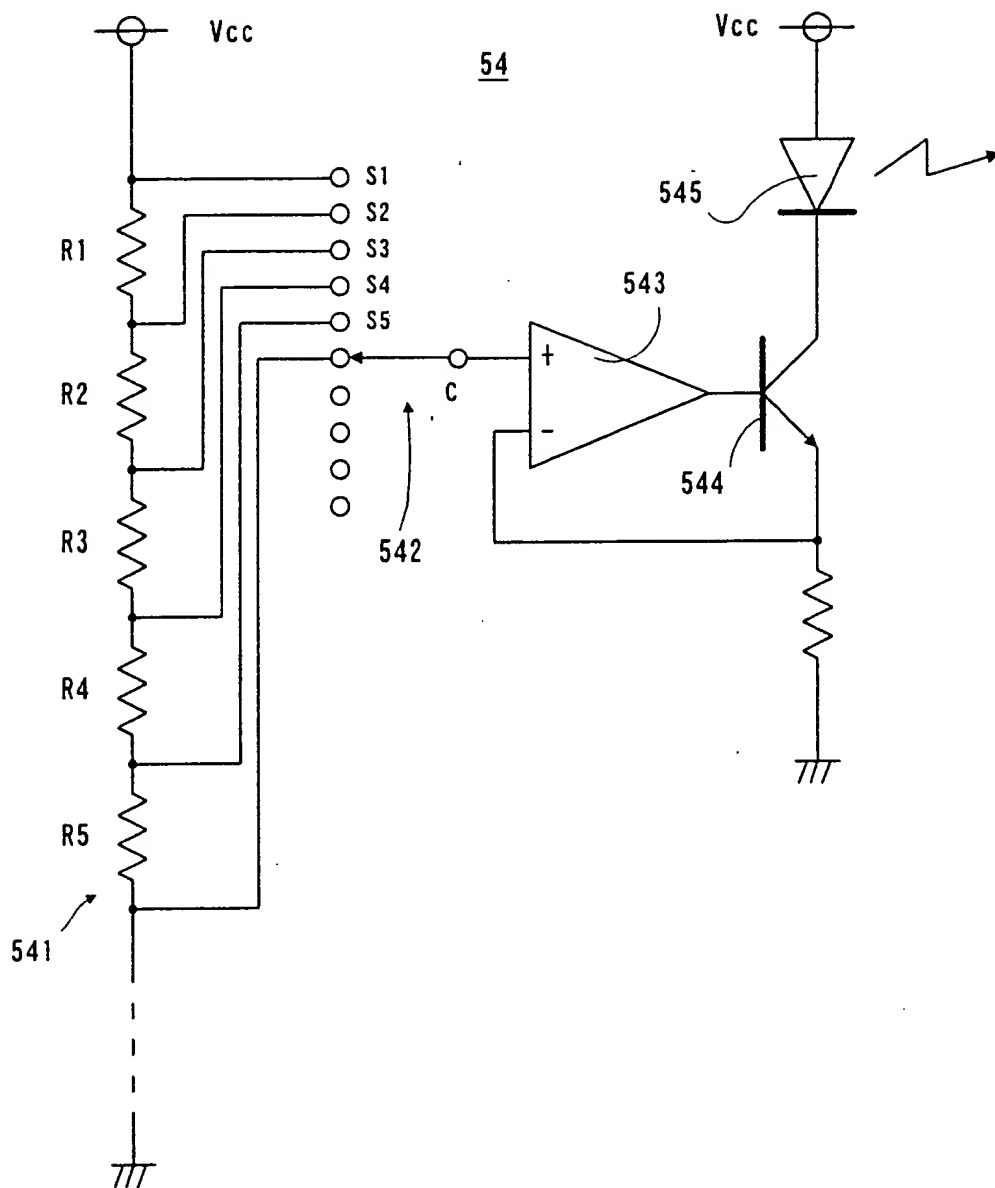

FIG. 6

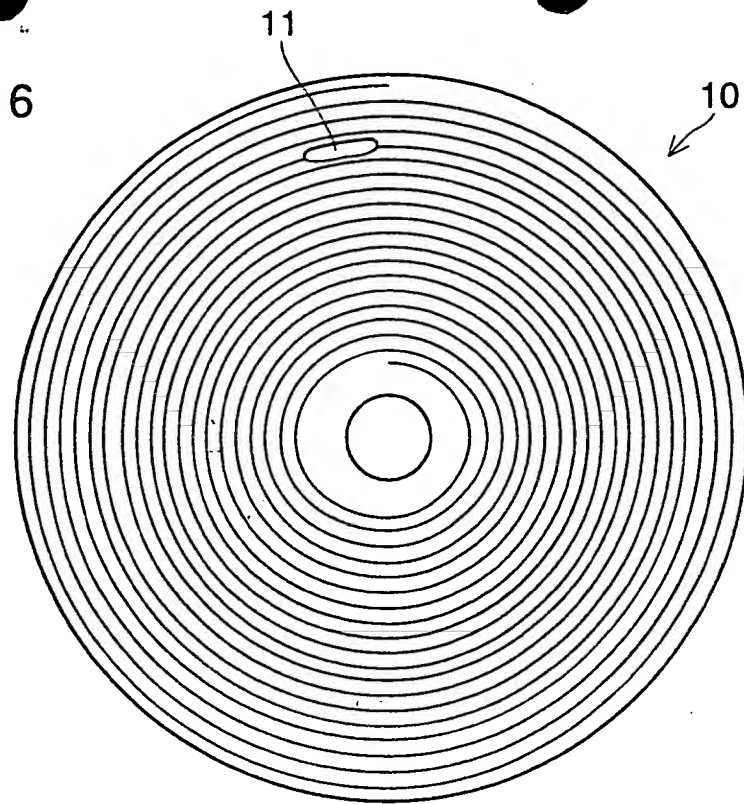

FIG. 7



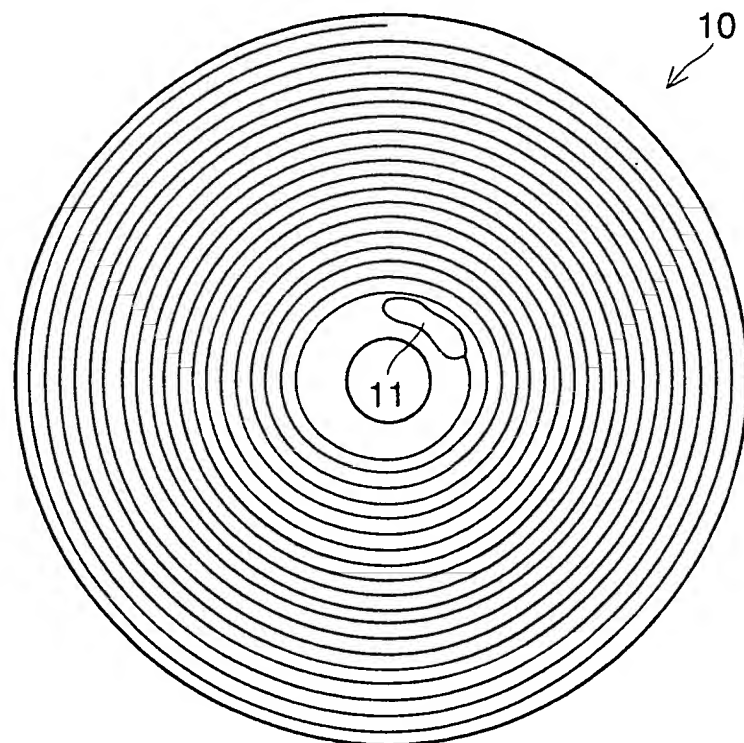

404000-000000

THE UNIVERSITY OF CHICAGO



THE UNIVERSITY OF CHICAGO



FIG. 10

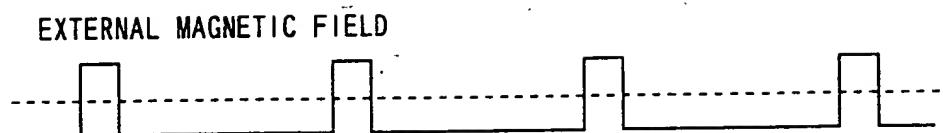

FIG. 11

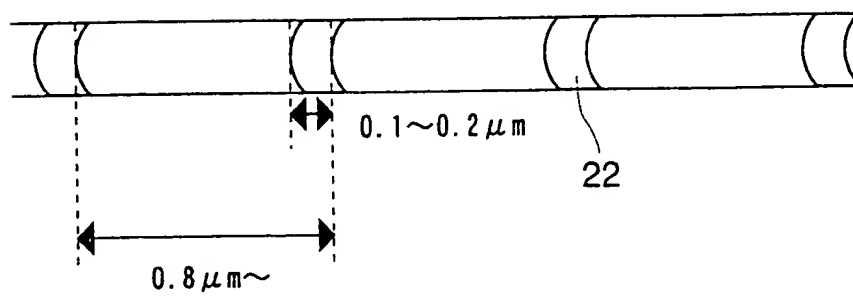

FIG. 12



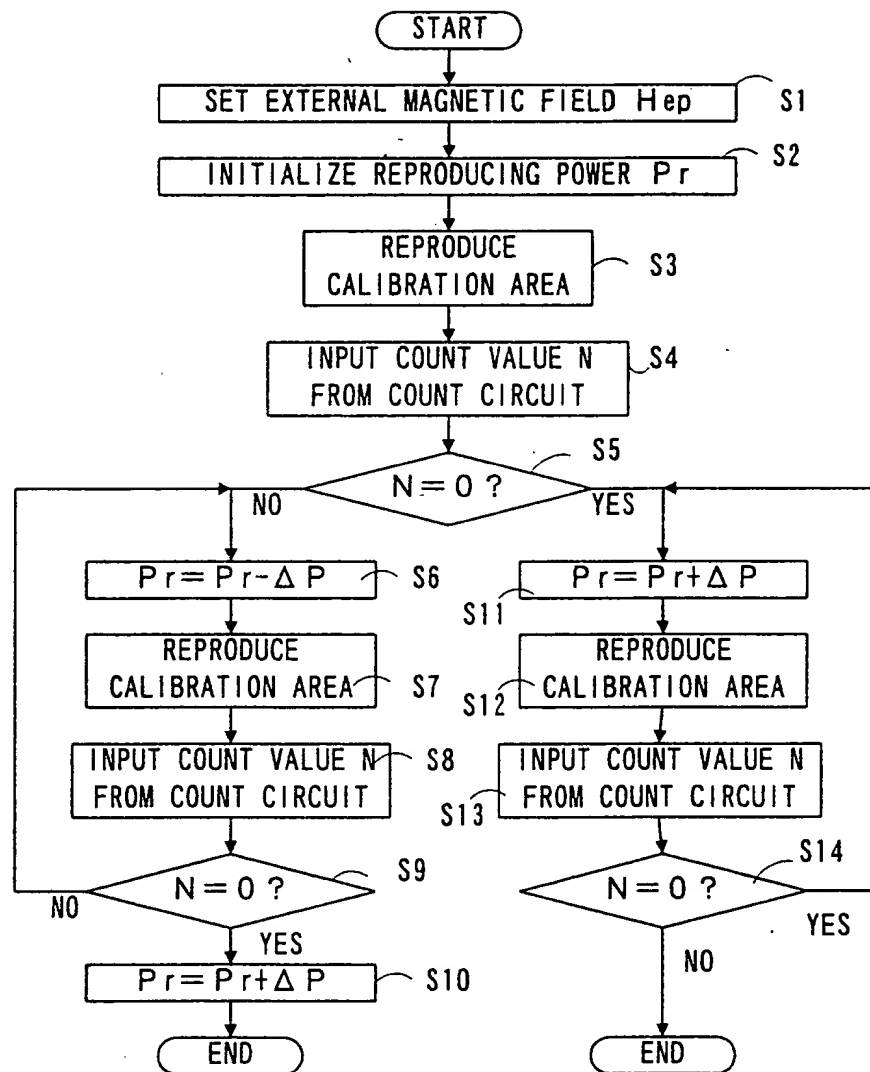

**SECRET**

The ECG tracing shows a regular rhythm with narrow QRS complexes. The PR interval is normal, and the QRS complex is narrow, indicating a supraventricular origin. The rhythm is regular, and the baseline is stable.